



Usefulness of Fecal Calprotectin Measurement in a Pediatric Patient with Crohn's Disease.

メタデータ	<p>言語: English</p> <p>出版者: The Fukushima Society of Medical Science</p> <p>公開日: 2025-01-29</p> <p>キーワード (Ja):</p> <p>キーワード (En): pancreatitis, incomplete pancreas divisum, pediatric Crohn' s disease, calprotectin, Humans, Crohn Disease, Leukocyte L1 Antigen Complex, Female, Feces, Adolescent, Pancreatitis</p> <p>作成者: Inoue, Shota, Ito, Kana, Zaha, Kiyotaka, Yoshida, Yusuke, Sekinaka, Yujin, Kawamura, Yoichi</p> <p>メールアドレス:</p> <p>所属:</p>
URL	<p>https://fmu.repo.nii.ac.jp/records/2002352</p>

[Case report]



Usefulness of Fecal Calprotectin Measurement in a Pediatric Patient with Crohn's Disease

Shota Inoue¹⁾, Kana Ito¹⁾, Kiyotaka Zaha¹⁾, Yusuke Yoshida¹⁾,
Yujin Sekinaka¹⁾ and Yoichi Kawamura¹⁾

¹⁾*Department of Pediatrics, Japan Self Defense Forces Central Hospital, Tokyo, Japan*

(Received July 24, 2023, accepted July 30, 2024)

Abstract

Acute pancreatitis in children in Japan is often caused by an anatomical abnormality of the pancreatic and bile duct, resulting in fever, abdominal pain, vomiting, diarrhea, and other symptoms. Crohn's disease, however, is a chronic granulomatous inflammatory bowel disease with ulcerative lesions of the intestinal tract of unknown cause that occurs mainly in young people, with symptoms similar to those of acute pancreatitis. We report a case of acute pancreatitis diagnosed in a patient not only with incomplete fusion of the pancreatic duct but also with Crohn's disease. A 14-year-old girl, healthy by nature, presented to our hospital with complaints of abdominal pain and diarrhea. She was initially diagnosed as having acute pancreatitis due to incomplete pancreas divisum. However, a high level of fecal calprotectin led to endoscopic examination, which resulted in the diagnosis of Crohn's disease. Fecal calprotectin can be useful in the diagnosis of inflammatory bowel disease associated with acute pancreatitis in children. Although the relationship between inflammatory bowel disease and acute pancreatitis has not yet been clarified, we suggest that in the present case, acute pancreatitis may have manifested as a complication of Crohn's disease and an underlying case of incomplete pancreas divisum.

Key words : pancreatitis, incomplete pancreas divisum, pediatric Crohn's disease, calprotectin

Introduction

Acute pancreatitis (AP) in children in Japan is often caused by an anatomical abnormality of the pancreatic and bile duct, resulting in fever, abdominal pain, vomiting, diarrhea, and other symptoms¹⁾. Crohn's disease (CD), however, is a chronic granulomatous inflammatory bowel disease (IBD) with ulcerative lesions of the intestinal tract of unknown cause that occurs mainly in young people, with symptoms similar to those of AP²⁾. As most instances of CD gradually progress with the advancement of clinical symptoms, diagnosing CD in the preclinical stage can be challenging. Recently, fecal calprotectin was shown to be a noninvasive and use-

ful biomarker in the diagnosis of IBD³⁾. We describe a case of presymptomatic or mild CD that was diagnosed by measurement of fecal calprotectin level soon after the development of AP in a patient with incomplete pancreas divisum.

Case report

A 14-year-old girl had been well until two weeks earlier when she began to experience diarrhea, fever, and abdominal pain. The fever subsided over one day, but the diarrhea and abdominal pain continued.

Her past medical history and family history were not significant. Diarrhea occurred 3-4 times

Corresponding author : Shota Inoue, MD. E-mail : c.hosp.ped.official@gmail.com

©2024 The Fukushima Society of Medical Science. This article is licensed under a Creative Commons [Attribution-NonCommercial-ShareAlike 4.0 International] license.
<https://creativecommons.org/licenses/by-nc-sa/4.0/>

a day, with watery stools and no gross hematochezia. Her height was 154.8 cm (-0.39 SD), weight was 42.5 kg (-1.15 SD), and her vital signs were stable. Physical examination revealed tenderness in the right lower abdomen and decreased intestinal peristalsis. There were no other findings of anorectal lesions or arthralgia. Laboratory results showed a lipase level of 811 U/L, amylase level of 309 U/L, and C-reactive protein (CRP) level of 1.08 mg/dL (Table 1). Contrast-enhanced computed tomography (CT) scan showed a pancreas of age-appropriate size, inflammation not extending beyond the pancreas, and no contrast-enhanced area, but edematous changes were observed in the perirectal wall (Fig. 1a, b). Abdominal echography showed an enlarged pancreatic head measuring 29.8 mm (Fig. 1c). Our patient presented with acute abdominal pain and elevated levels of pancreatic enzymes in

the blood. In accordance with Japanese guidelines for the management of AP, a diagnosis of AP was established, with the severity determined to be mild at hospital admission. Thereafter, abdominal pain and diarrhea became mild by treatment only with bowel rest achieved by nothing per os (NPO), and her pancreatic enzymes tended to improve. A fat-controlled diet was started on day five of hospitalization, after which the amount of fat was gradually increased. Magnetic resonance cholangiopancreatography (MRCP) showed unclear delineation of a suspected incomplete pancreas divisum. Her clinical symptoms subsided, and she was discharged on hospital day eight on a continued fat-controlled diet. Immediately after discharge, however, the patient experienced recurrent epigastric and back pain after each meal, and diarrhea occurred 2–3 times per day. On day three after discharge, vomiting, epigastric

Table 1. Laboratory Results

Test	Admission	Re-Admission	3 months after discharge
WBC	5,800	4,120	6,200 / μ L
Stab	3.0	3.5	%
Seg	64.0	57.5	69.0 %
Lymph	23.0	26.5	23.5 %
Baso	0.5	2.0	1.0 %
Eosino	4.0	2.0	1.0 %
Mono	5.5	8.5	5.0 %
Hb	13.4	13.3	12.0 g/dL
Plt	501	368	399 $\times 10^3$ / μ L
Na	139	152	140 mEq/L
K	4.0	4.6	3.8 mEq/L
Cl	102	103	105 mEq/L
Ca	9.2	9.9	9.6 mg/dL
Alb	3.4	3.5	3.8 mg/dl
T-Bil	0.33	0.48	0.51 mg/dL
AST	15	13	18 IU/L
ALT	12	8	13 IU/L
BUN	8	7	12 mg/dL
Cre	0.46	0.42	0.55 mg/dL
Amylase	309	521	134 U/L
Lipase	811	1649	103 U/L
CRP	1.08	2.46	0.06 mg/dL
IgG	1077		mg/dL
IgG4	21		mg/dL
Fecal calprotectin		>6,000	270 mg/kg
ANA	(–)		
FIT	(–)		

WBC : white blood cell, Hb : hemoglobin, Plt : platelet, Alb : albumin, T-Bil : total bilirubin, AST : aspartate aminotransferase, ALT : alanine, BUN : blood urea nitrogen, Cre : creatinine, CRP : C-reactive protein transaminase, IgG : immunoglobulin G, ANA : antinuclear antibody, FIT : fecal immunochemical test.

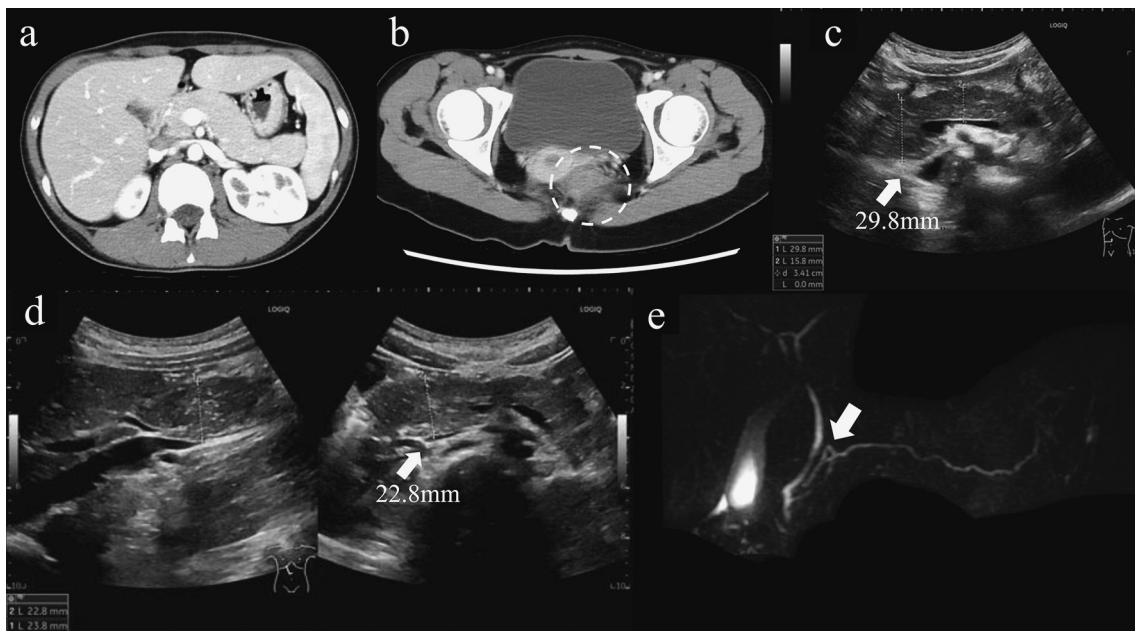

Fig. 1. Computed tomographic (CT), abdominal echographic, and magnetic resonance (MR) cholangiopancreatographic findings.

(a) Contrast-enhanced CT scan of the abdomen on first admission. The pancreas was of an age-appropriate size and showed no contrast-enhanced area. Inflammation did not extend beyond the pancreas. (b) Contrast-enhanced CT of the abdomen on first admission. Edematous changes in the perirectal wall were observed (white dashed circle). (c) Abdominal echography on first admission. The pancreatic head was enlarged to 29.8 mm (white arrow). (d) Abdominal echography after relief of symptoms. The pancreatic head had shrunk to 22.8 mm, clearly smaller than in (c) (white arrow). (e) Magnetic resonance cholangiopancreatography showed that the dorsal pancreatic duct joins the main ventral pancreatic duct (white arrow).

pain, and back pain worsened, and the patient returned to the hospital the next day. Laboratory results showed lipase at 1649 U/L, amylase at 521 U/L, CRP at 2.46 mg/dL, and fecal calprotectin >6,000 mg/kg (Table 1). The patient was diagnosed as having a relapse of AP and was readmitted to hospital. As before, clinical symptoms subsided after she was placed on NPO status. After the symptoms became mild, abdominal echography showed no enlargement of the pancreatic head, and re-evaluation with MRCP showed delineation of the dorsal pancreatic duct and a meandering ventral pancreatic duct, which led to the diagnosis of incomplete pancreas divisum (Fig. 1d, e). Thereafter, the patient was started on a fat-controlled elemental diet, camostat mesilate, and Sanactase. Although there was no relapse of symptoms after increasing the fat dose, the pancreatic enzymes showed no tendency to decrease.

The patient's high fecal calprotectin level and edematous wall thickening on CT raised the possibility that the IBD itself might have either coexisted with or caused the AP. Colonoscopy showed an ulcer on the lower lip of the ileocecal valve and deformity due to scarring of a recurrent ulceration along

with circular shallow ulcers in the descending colon, sigmoid colon, and rectum (Fig. 2a-c). Upper gastrointestinal endoscopy revealed a bamboo sign from the curvature of the stomach to the cardia (Fig. 2d), but there was no gross lesion in the duodenum. Histological examination revealed noncaseating granulomas in the colon, stomach, and duodenum (Fig. 2e, f). Magnetic resonance enterography showed no abnormal dilation or stricture within the small intestine on hospital day 30. Thus, the patient met Japanese diagnostic criteria for CD and was diagnosed as having CD of mild-to-moderate activity. Prednisolone was administered with an induction dose of 20 mg. Her pancreatic enzymes improved, and she was discharged on hospital day 43. The prednisolone was tapered, a 5-ASA drug was introduced without symptom relapse, and her symptoms remained controlled. At 3 months from discharge, her abnormal pancreatic enzyme levels showed improvement (Table 1).

Discussion

We encountered a case of pediatric AP with incomplete pancreas divisum and presymptomatic or

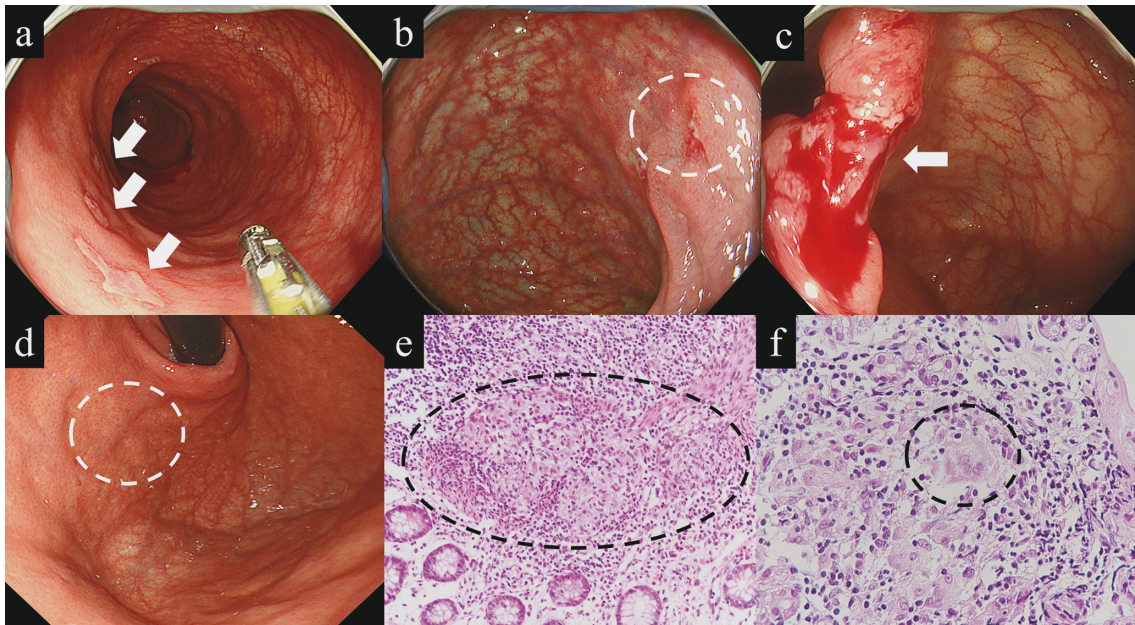

Fig. 2. Colonoscopy and pathological findings.

(a) Colonoscopy. Circular shallow ulcers are scattered over the sigmoid colon (*white arrows*). (b) Colonoscopy. Circular shallow ulceration of the descending colon (*white dashed circle*). (c) Colonoscopy. Ulceration and deformity due to scarring suspected to be from recurrent ulceration of the inferior lip of the ileocecal valve (*white arrow*). (d) Upper gastrointestinal endoscopy. A bamboo sign is present from the curvature of the stomach to the cardia (*white dashed circle*). (e) Pathological findings from the colon (H & E stain, $\times 200$). The histopathological image depicts noncaseating granulomas (*black dashed circle*). (f) Pathological findings from the stomach (H & E stain, $\times 400$). The histopathological image similarly depicts noncaseating granulomas (*black dashed circle*).

mild CD. Although the diagnosis of presymptomatic or mild CD is challenging, as pediatricians, we should consider the coexistence of IBD in pediatric AP. Fecal calprotectin measurement offers the potential to diagnose and evaluate complications of IBD.

Pediatric AP results from multiple factors such as genetic causes, pancreatic anomalies, gallstones and microlithiasis, medications, and additional risk factors of trauma, metabolic disorders, infections, systemic disease, and autoimmune pancreatitis⁽⁴⁾. Our patient's pancreatic anomaly had the potential to cause development of AP. A large study found a 1.5- to 4-fold increased risk of AP in patients with IBD compared with healthy controls, although the pathophysiology for this remains unknown⁽⁵⁻⁸⁾. In the present case, the exact relationship between her AP and CD remained unclear.

Calprotectin is a calcium-binding protein component of neutrophils and is released in the presence of inflammation. Calprotectin in stool correlates with neutrophil infiltration in the intestinal tract⁽⁹⁾. Fecal calprotectin is a useful tool with which to diagnose IBD along with endoscopic evaluation of disease activity in IBD^(3,10). In general, the gold standard for the diagnosis and evaluation of CD is

endoscopy and histopathology, but these are invasive, expensive tests, and general anesthesia is sometimes required in children, making such tests not easily performed⁽³⁾. As most instances of CD gradually progress with the appearance of clinical symptoms, diagnosing CD in the preclinical stage can be challenging. In fact, it was difficult to determine the indication for endoscopy in our patient because her symptoms could be explained as the course of AP due to incomplete pancreas divisum. The diagnostic utility of fecal calprotectin showed excellent negative predictive value in ruling out IBD in symptomatic undiagnosed patients⁽¹¹⁾. While only scattered data are present on optimal calprotectin threshold values in pediatric patients, the European Society for Paediatric Gastroenterology, Hepatology, and Nutrition has reported a level of >250 mg/kg as being predictive of mucosal inflammation⁽¹²⁾. High fecal calprotectin levels and abnormal CT findings of edematous changes in the perirectal wall suggest the possibility of coexisting IBD. Because of the difficulty in diagnosing CD in the asymptomatic or early clinical stage, fecal calprotectin measurement in the screening of patients suspected of having IBD offers the potential to establish the coexistence of IBD accurately and quickly.

Informed consent

Written informed consent was obtained from the patient's parents for publication of this case report.

Conflict of interest

The authors declare no conflict of interest.

Acknowledgement

The authors thank Rise Japan LLC for carefully proofreading the manuscript.

Author contributions

S.I. wrote the manuscript. K.I., K.Z., Y.Y., Y.S., and Y.K. supervised the manuscript. All authors read and approved the final manuscript.

References

1. Suzuki M, Fujii T, Takahiro K, Ohtsuka Y, Nagata S, Shimizu T. Scoring system for the severity of acute pancreatitis in children. *Pancreas*, **37**(2) : 222-223, 2008.
2. Kaser A, Zeissig S, Blumberg RS. Inflammatory bowel disease. *Annu Rev Immunol*, **28** : 573-621, 2010.
3. Fagerberg UL, Lööf L, Lindholm J, Hansson LO, Finkel Y. Fecal calprotectin : a quantitative marker of colonic inflammation in children with inflammatory bowel disease. *J Pediatr Gastroenterol Nutr*, **45**(4) : 414-420, 2007.
4. Uc A, Husain SZ. Pancreatitis in Children. *Gastroenterology*, **156**(7) : 1969-1978, 2019.
5. Harbord M, Annese V, Vavricka SR, *et al.* The first European evidence-based consensus on extra-intestinal manifestations in inflammatory bowel disease. *J Crohns Colitis*, **10**(3) : 239-254, 2016.
6. Rasmussen HH, Fonager K, Sørensen HT, Pedersen L, Dahlerup JF, Steffensen FH. Risk of acute pancreatitis in patients with chronic inflammatory bowel disease. A Danish 16-year nationwide follow-up study. *Scand J Gastroenterol*, **34** : 199-201, 1999.
7. Munk EM, Pedersen L, Floyd A, Nørgård B, Rasmussen HH, Sørensen HT. Inflammatory bowel diseases, 5-aminosalicylic acid and sulfasalazine treatment and risk of acute pancreatitis : a population-based case-control study. *Am J Gastroenterol*, **99**(5) : 884-888, 2004.
8. Morinville VD, Husain SZ, Bai H, *et al.* Definitions of pediatric pancreatitis and survey of present clinical practices. Published correction appears in *J Pediatr Gastroenterol Nutr*, **56**(4) : 459, 2013.
9. Røseth AG, Schmidt PN, Fagerhol MK. Correlation between faecal excretion of indium-111-labelled granulocytes and calprotectin, a granulocyte marker protein, in patients with inflammatory bowel disease. *Scand J Gastroenterol*, **34**(1) : 50-54, 1999.
10. Dolwani S, Metzner M, Wassell JJ, Yong A, Hawthorne AB. Diagnostic accuracy of faecal calprotectin estimation in prediction of abnormal small bowel radiology. *Aliment Pharmacol Ther*, **20**(6) : 615-621, 2004.
11. Konikoff MR, Denson LA. Role of fecal calprotectin as a biomarker of intestinal inflammation in inflammatory bowel disease. *Inflamm Bowel Dis*, **12**(6) : 524-534, 2006.
12. Turner D, Levine A, Escher JC, *et al.* Management of pediatric ulcerative colitis : joint ECCO and ESPGHAN evidence-based consensus guidelines. *J Pediatr Gastroenterol Nutr*, **55**(3) : 340-361, 2012.