



Four cases of isolated fallopian tube torsion successfully treated with laparoscopic surgery: A case series

メタデータ	<p>言語: English</p> <p>出版者: The Fukushima Society of Medical Science</p> <p>公開日: 2024-07-26</p> <p>キーワード (Ja):</p> <p>キーワード (En): adnexal torsion, isolated fallopian tube torsion (IFTT), paraovarian cyst, hydrosalpinx, laparoscopic surgery, Humans, Female, Adult, Laparoscopy, Middle Aged, Fallopian Tube Diseases, Torsion Abnormality, Young Adult</p> <p>作成者: Yazawa, Riho, Yazawa, Hiroyuki, Anjyo, Kazuki, Inazuki, Akari</p> <p>メールアドレス:</p> <p>所属:</p>
URL	<p>https://fmu.repo.nii.ac.jp/records/2002106</p>

[Case report]



Four cases of isolated fallopian tube torsion successfully treated with laparoscopic surgery : A case series.

Riho Yazawa¹⁾, Hiroyuki Yazawa¹⁾, Kazuki Anjyo²⁾ and Akari Inazuki²⁾.

¹⁾Department of Obstetrics and Gynecology, Fukushima Red Cross Hospital, ²⁾Junior Resident, Fukushima Red Cross Hospital.

(Received December 25, 2023, accepted February 19, 2024)

Abstract

We report four cases of isolated fallopian tube torsion (IFTT) successfully treated with laparoscopic surgery over the past 10 years.

Two young women (each 19 years old) were IFTT with paraovarian cyst (POC) and tubal preservation was possible with detorsion and cystectomy. The other two patients (a 41-year-old woman with hydrosalpinx and a 50-year-old woman with hematosalpinx) underwent salpingectomy and adnexectomy, respectively, because there was no desire for tubal preservation. One patient had emergency surgery due to severe abdominal pain, one had semi-emergency surgery due to mild abdominal pain, and the other two were diagnosed during scheduled surgery without symptoms.

Although IFTT was considered a very rare disease, our case series and recent reports suggest that it may have been underestimated, as it accounts for approximately 10% of adnexal torsion cases. Preoperative diagnosis of IFTT may be more difficult than for adnexal torsion because of its infrequency and nonspecific, vague clinical symptoms. Since the prevalent age for this disease is young, as in our first 2 patients, early surgical intervention to preserve the fallopian tubes should be chosen when necessary, and it seems to be important for gynecologists to be aware of this disease for earlier diagnosis and appropriate surgical intervention.

Key words : adnexal torsion, isolated fallopian tube torsion (IFTT), paraovarian cyst, hydrosalpinx, laparoscopic surgery

Introduction

Isolated fallopian tube torsion (IFTT) is defined as torsion of only the fallopian tube without any ovarian involvement¹⁾. Although IFTT was considered to be rarely responsible for gynecological acute abdomen, its actual incidence was unknown and may be higher than that reported in the previous literature^{1,2)}. In this article, we present 4 cases of IFTT that were diagnosed and successfully treated by laparoscopic surgery.

Cases

The detailed characteristics of Cases 1-4 are

presented in Table 1.

Case 1.

A 19-year-old woman with no history of sexual intercourse and no significant medical history was referred to our department for treatment of bilateral cystic pelvic masses with left abdominal pain. Magnetic resonance imaging (MRI) revealed bilateral cystic masses in the pelvic cavity, showed low signal intensity on T1-weighted images (WI) and high signal intensity on T2-WI, leading to the diagnosis of bilateral paraovarian cysts (POCs) (Fig. 1A, B). The patient's abdominal pain was mild and resolved spontaneously, and she was followed up as an outpatient at her request. Twenty days later, however, she re-

Corresponding author : Hiroyuki Yazawa E-mail : iyoku12@fukushima-med-jrc.jp

©2024 The Fukushima Society of Medical Science. This article is licensed under a Creative Commons [Attribution-NonCommercial-ShareAlike 4.0 International] license.
<https://creativecommons.org/licenses/by-nc-sa/4.0/>

Table 1. Details of the characteristics of 4 cases of IFTT.

case	age	G-P	side	tumor	size in MRI (mm)	twist times	pain	nausea	fever (°C)	WBC / CRP	tumor marker	emer-gency#	operation	pathology
1	19	0-0	L	POC	53×46	4.5	+	+	37.3	WNL	CA19-9 : 63.4 CA125 : 36.9	+ *20-days **0-day	cystec-tomy	serous cyst
2	19	0-0	L	POC	75×60	3.0	-	-	36.7	WNL	WNL	- *65-days	cystec-tomy	serous cyst
3	41	2-1	R	POC HDS	50×44 23×17	2.0	±	-	36.7	WNL	WNL	- *29-days	salpin-gectomy	hydro-salpinx
4	50	3-2	R	OC HMS	60×40	2.0	+	+	37.1	WBC : 9100 CRP : 0.30	WNL	± *3-days	adnec-tomy	hemato-salpinx

IFTT : isolated fallopian tube torsion, POC : paraovarian cyst, HDS : hydrosalpinx, HMS : hematosalpinx, OC : ovarian cyst
WNL : within normal limits. G-P : gravida and para.

#emergency : + : emergency surgery, - : scheduled surgery, ±: sub emergency surgery.

*days from initial consultation to surgery, **days from abdominal pain to surgery.

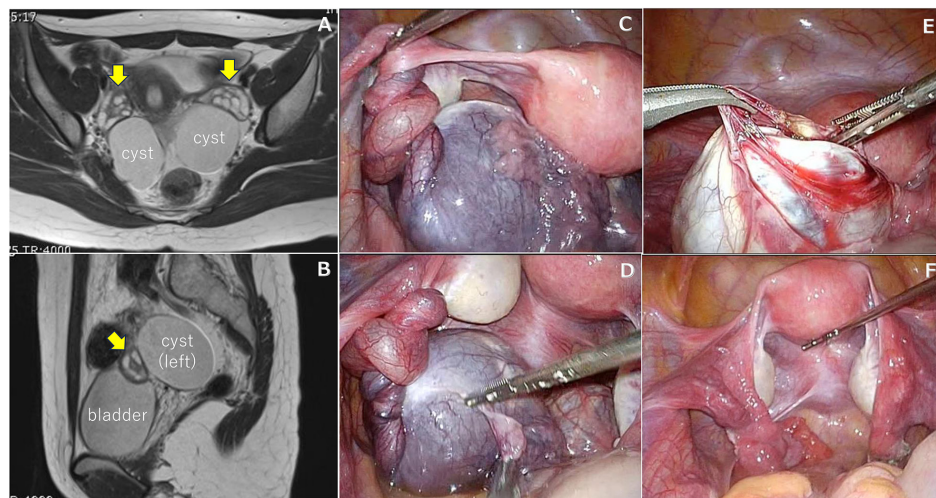

Fig. 1. MRI and laparoscopic surgical findings in Case 1.

MRI showed bilateral simple cystic tumors in the pelvic cavity (A) and bilateral normal ovaries adjacent to the cystic tumors (A, arrows), leading to the diagnosis of POCs. Laparoscopic findings revealed a left POC and a distal fallopian tube twisted 4.5 times, and IFTT was diagnosed (C, D). The left side of the torsion was released, the bilateral POCs were enucleated, and the surgery was completed (E, F).

turned to the hospital with recurrent left lower abdominal pain, and under suspicion of adnexal torsion, emergency laparoscopic surgery was performed on the same day. Laparoscopic findings revealed bilateral POCs with normal-sized bilateral ovaries. The left fallopian tube was twisted 4.5 times, and the POC and fallopian tube showed purple discoloration, leading to a diagnosis of IFTT (Fig. 1C, D). After the torsion was released, the color of the fallopian tubes improved, and enucleation of the POC was performed. POC enucleation was also performed on the right side (Fig. 1E, F). Postoperative histopathology revealed bilateral POCs with no malignant findings. The patient's postoperative course was good.

Case 2.

A 19-year-old woman with no history of sexual intercourse was referred to our department because of a 7-cm pelvic mass. The patient had no abdominal pain. MRI revealed a 7-cm left cystic mass in the pelvic cavity, with a normal ovary adjacent to the cyst. The cystic mass showed low signal intensity on T1-WI and high signal intensity on T2-WI, leading to a diagnosis of POC (Fig. 2A, B). Laparoscopic surgery was scheduled for about 2 months later. Surgery showed that the left fallopian tube was twisted 3 times, involving a POC, with no color change, and the diagnosis of IFTT was made (Fig.

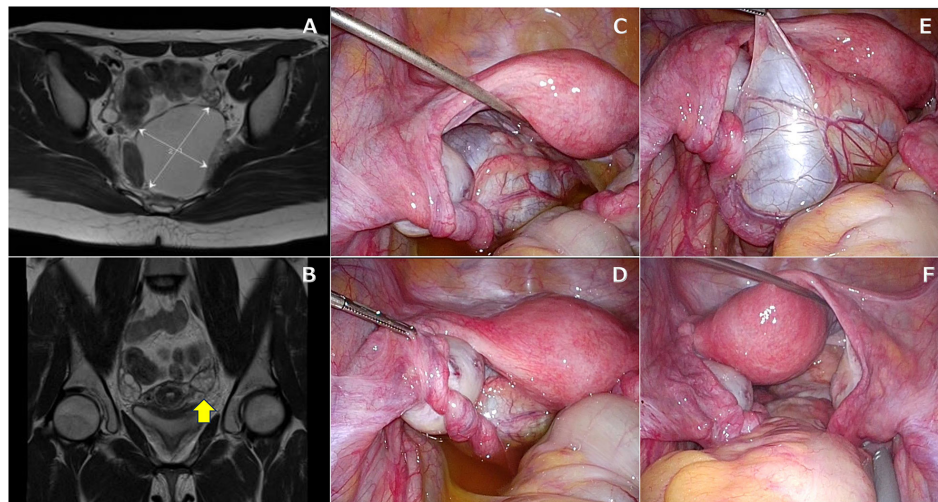

Fig. 2. MRI and laparoscopic surgical findings in Case 2.

MRI showed a 75 mm × 60 mm simple cystic tumor on the left side of the pelvic cavity (A) and a left normal ovary adjacent to the cystic tumor (B, arrow), leading to the diagnosis of POC. Laparoscopic findings revealed a left POC and a distal fallopian tube twisted 3 times, and IFTT was diagnosed (C, D). After the torsion was released, the POC was enucleated and the surgery was completed (E, F).

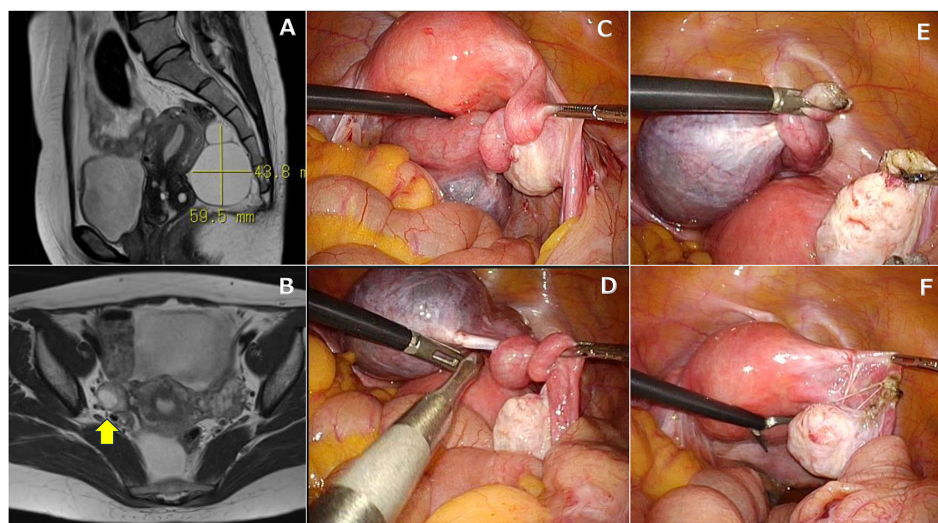

Fig. 3. MRI and laparoscopic surgical findings in Case 3.

MRI showed a bifid cystic tumor with large and small sections on the right side of the pelvic cavity (the large cyst was a POC, and the small cyst was a hydrosalpinx) (A), and a normal ovary adjacent to the cystic tumor (B, arrow), leading to the diagnosis of POC. Laparoscopic findings revealed a right POC and an enlarged distal fallopian tube twisted 2 times, and IFTT was diagnosed (C). Right salpingectomy was performed, and the surgery was completed (E, F).

2C, D). After the torsion was released, enucleation of the POC was performed (Fig. 2E, F). Postoperative histopathology revealed POC with no malignant findings. The patient's postoperative course was good.

Case 3.

A 41-year-old woman, gravida 2, para 1 requested laparoscopic surgery for occasional lower

abdominal pain that she had been experiencing since a previously diagnosed right 5-cm hydrosalpinx. MRI revealed a bifid cystic tumor on the right side of the pelvis, with low signal intensity on T1-WI and high signal intensity on T2-WI, as well as a normal ovary adjacent to the tumor (Fig. 3A, B). These findings led to the diagnosis of POC and hydrosalpinx. Laparoscopic surgical findings included a right POC and hydrosalpinx, and the fallopi-

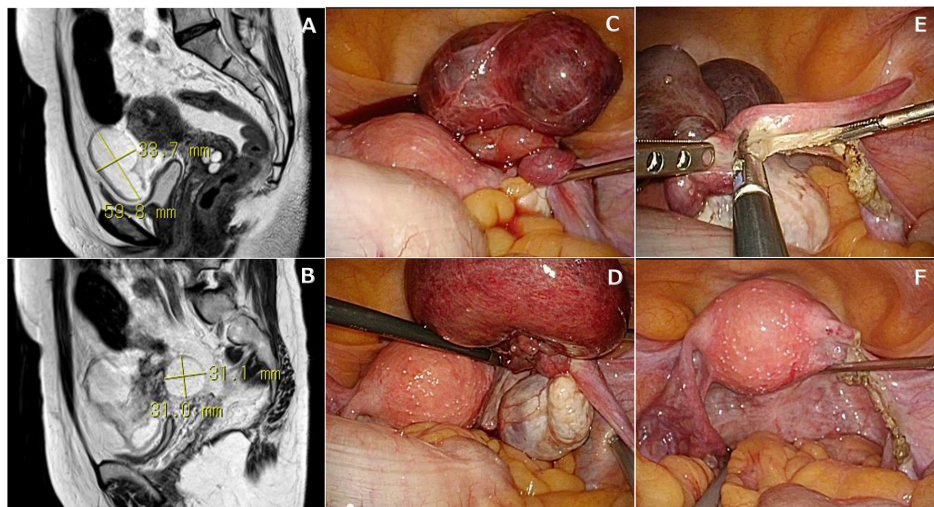

Fig. 4. MRI and laparoscopic surgical findings in Case 4.

MRI showed a 6 cm \times 4 cm cystic tumor anterior to the uterus on the right side of the pelvic cavity (A), and a normal ovary with a small cyst adjacent to the ipsilateral cystic tumor (B), leading to the diagnosis of a right ovarian cyst and hydrosalpinx. Laparoscopic findings revealed that the right fallopian tube, including hydrosalpinx, was twisted 2 times (C), and a small cyst was found in the ovary but without torsion (D); IFTT was diagnosed. Right adenectomy was performed and the surgery was completed (E, F).

an tube was twisted 2 times, involving the POC, resulting in a diagnosis of IFTT (Fig. 3C, D). Right salpingectomy was performed because the patient had no desire to have a baby (Fig. 3E, F). Postoperative histopathology revealed hydrosalpinx with no malignant findings. The patient's postoperative course was good.

Case 4.

A 50-year-old woman, gravida 2, para 1, with right lower abdominal pain was referred to our department on suspicion of adnexal torsion. MRI showed a right hydrosalpinx 3 \times 6 cm in size and a right ovarian cyst 3 cm in diameter (Fig. 4A, B). Adnexal torsion was suspected; thus, laparoscopic surgery was performed. The right fallopian tube, including the hydrosalpinx but not the ovary, was twisted 2 times, and a diagnosis of IFTT was made and a right adenectomy was performed (Fig. 4C–F). Postoperative histopathology revealed a luteal cyst in the right ovarian cyst as well as hematosalpinx. The patient's postoperative course was good.

Discussion

IFTT is defined by torsion of only the fallopian tube without any ovarian involvement¹⁾. The condition was first reported in 1980 by Bland-Sutton³⁾, and its incidence was unknown until recently. IFTT was considered to be one of the rarest

causes of gynecological acute abdomen, with a previously reported frequency of 1 in 500,000 to 1.5 million^{4,5)}. In a recent study, however, Hagege *et al.* described encountering 9 cases of IFTT in 3 years, representing 14% of all patients with proven adnexal torsion²⁾. According to previous reports on the frequency of adnexal torsion^{6,7)}, the authors estimated the frequency of IFTT to be 1 in 100,000 women per year²⁾, which is more common than previously reported. Consistent with their findings, a review of surgically excised benign ovarian tumors at our hospital over the past 10 years showed that IFTT occurred in 4 of 43 cases of adnexal torsion (9.3%), also suggesting that it is not as rare as previously reported (unpublished data).

The causes of IFTT can be broadly classified into those intrinsic or extrinsic to the fallopian tubes. The former include hydrosalpinx, hematosalpinx, tubal tumor, tubal elongation, and tubal malformation, while the latter include POCs, pelvic infection, laxity of the ligament due to pregnancy, etc.⁸⁾ In our IFTT, 3 patients had POCs (extrinsic) and 1 had hematosalpinx (intrinsic).

POCs are found in about 3–20% of adnexal tumors^{9,10)}, and they develop from the peritoneal mesothelium, paramesonephric remnants, or occasionally from mesonephric remnants¹¹⁾. POCs are generally benign; borderline or even malignant paraovarian tumors are rarely encountered¹²⁾. In a review of 20 cases of IFTT with POCs, Qian *et al.* reported that IFTT was more common in young pa-

tients, with 13 of the 20 cases occurring in adolescence at a median age of 15 years¹³. The mean tumor diameter at the time of fallopian tube torsion was 5 cm (2-9 cm), and it is assumed that tumors with a diameter greater than 5 cm are at high risk of torsion¹³. In our case series, Cases 1-3 had POCs of 5-7 cm in diameter, and the risk of torsion was therefore considered to be high. On the other hand, a study of 30 patients with IFTT who were under 15 years of age reported that the most common cause was hydrosalpinx, in 10 cases¹⁴.

It has been reported that IFTT is characterized by diffuse rather than local abdominal pain, and that compared to adnexal torsion, symptoms are often vague and indistinct, which often makes the diagnosis difficult^{2,11}. In our case series, emergency surgery due to pain was performed only in Case 1, while Case 4 was a semi-emergency and in Cases 2 and 3, the diagnosis of ITFF was made incidentally during surgery scheduled for a POC. Thus the percentage of these cases in which emergency surgery was required was significantly lower than the rate of such surgery for adnexal torsion at our hospital (67%, 26 of 39 cases, unpublished data). In contrast to adnexal torsion, IFTT does not involve large ovarian arteriovenous vessels; thus, the degree of blood flow disturbance is assumed to be less severe. This may be due in part to mild symptoms caused by congestion and ischemia.

The diagnosis of IFTT appears to be relatively difficult. Although the “break sign” and “tapered sign,” which indicate tapered cyst structures, and the “coiling sign,” which reflects coiled fallopian tubes, are considered to be characteristic features of IFTT¹⁵, it is often difficult to make a preoperative diagnosis based on these findings. In a report, only 8 of 27 cases of IFTT were diagnosed preoperatively by ultrasound¹⁶. Even in our series, we suspected IFTT in 2 of the 4 cases (Cases 1 and 4), where the diagnosis of POC and hydrosalpinx was possible by preoperative imaging.

Surgical treatment for IFTT includes fallopian tube preservation surgery (detorsion ± cystectomy) and fallopian tube resection (salpingectomy). Even if the fallopian tubes are ischemic due to torsion, they can be preserved if blood flow can be resumed early by detorsion. Of the 4 cases of IFTT described here, salpingectomy and adenectomy were selected for Cases 3 and 4, in which there was no desire to preserve fertility, while tubal preservation surgery with detorsion and paraovarian cystectomy was chosen in Cases 1 and 2 because the patients were younger and it was judged that the fallopian

tubes could be preserved with detorsion.

In adnexal torsion, it has been reported that a delay in surgery of more than 10 hours increases the frequency of necrosis¹⁷. In IFTT, it was reported that adnexal necrosis progressed when pain persisted for more than 24 hours, leading to salpingectomy being selected more often in such cases¹⁸. Qian L *et al.* reported that salpingectomy was performed more frequently in cases with vomiting, suggesting that not only the duration of pain but also its degree is an important factor in the degree of necrosis¹³. These authors also found that there was no association between the number of torsion rotations and the degree of necrosis¹³. In our Case 1, the fallopian tubes were twisted 4.5 times, but after the torsion was released, the color tone recovered, and the fallopian tubes could be preserved without necrosis. This case reminded us of the importance of accurate diagnosis and early intervention, especially in patients in the age group where tubal preservation is desirable.

Conclusion

Although IFTT was previously considered to be very rare, recent reports and the data at our hospital suggest that its incidence may have been underestimated, as it accounts for approximately 10% of adnexal torsion cases, including those that are asymptomatic. Since most patients who develop IFTT are young, surgical intervention to preserve the fallopian tubes should be chosen as early as possible, if IFTT is suspected from the clinical course and the imaging modalities such as MRI. Gynecologists need to be aware of this disease, to understand its pathogenesis, and to be able to diagnose it as early as possible.

Conflicts of interest

The authors have no conflicts of interest to declare.

Patient consent

We obtained informed consent from all patients for the publication of this work.

References

1. Banerjee I, Thakur Y, Mukherjee G, Jadhav J, Sahare A. Isolated Fallopian Tube Torsion : A Rare Entity. Case Rep Obstet Gynecol. Article ID 3872201, 5 pages. 2021.

2. Hagege R, Sharvit M, Hamou B, Barzilay E, Pansky M, Barel O. Isolated Fallopian Tube Torsion : An Underdiagnosed Entity with Debatable Management. *J Minim Invasiv Gynecol*, **29** : 158-163, 2022.
3. Bland-Sutton J. Salpingitis and some of its effects. *Lancet*, **2** ; 1146-1148, 1890.
4. Casey RK, Damle LF, Gamez-Lobo V. Isolated Fallopian Tube Torsion in Pediatric and Adolescent Females : A Retrospective Review of 15 cases at a Single Institution. *J Pediatr Adolesc Gynecol*, **26** : 189-192, 2013.
5. Hansen OH. Isolated Torsion of the Fallopian Tube. *Acta Obstet Gynecol Scand*, **49** : 3-6, 1970.
6. Robertson JJ, Long B, Koyfman A. Myths in the Evaluation and Management of Ovarian Torsion. *J Emerg Med*, **52** : 449-456, 2017.
7. Yuk JS, Kim LY, Shin JY, Choi DY, Kim TY, Lee JH. A national population-based study of the incidence of adnexal torsion in the Republic of Korea, *Int J Gynaecol Obstet*, **129** : 169-170, 2015.
8. Blitz MJ, Appelbaum H. Torsion of fallopian tube remnant associated with noncommunicating rudimentary horn in adolescent girl with unicornuate uterus. *J Pediatr Adolesc Gynecol*, **27** : e97-99, 2014.
9. Kiseli M, Caglar GS, Cengiz SD, Karadag D, Yilmaz MB. Clinical diagnosis and complications of paratubal cysts : review of the literature and report of uncommon presentations. *Arch Gynecol Obstet*, **285**(6) : 1563-1569, 2012.
10. Tzur T, Tzur Y, Baruch S, Smorgick N, Melcer Y. Clinical presentation of paraovarian cysts. *Isr Med Assoc J*, **24**(1) : 15-19, 2022.
11. Alon AS, Kerner R, Ginath S, Barda G, Bar J, Sagiv MR. Clinical Characteristics of Women with Isolated Fallopian Tube Torsion Compared with Adnexal Torsion. *IMAJ* Vol21, 2019.
12. Ryu KJ, Kim IS, Bae HS, Lee JK, Lee NW, Song JY. Paratubal cancer found at the time of laparoscopic surgery for adnexal torsion : a case report and literature review. *Eur J Gynaecol Oncol*, **35**(6) : 741-744, 2014.
13. Qian L, *et al.* Isolated fallopian tube torsion with paraovarian cysts : a case report and literature review. *BMC Womens Health* **21** : 345, 2021.
14. Fukuta A, Esumi G, Tatsuta K, *et al.* Torsion of the fallopian tube in an adolescent girl. *Jpn J Pediatr Surg*, **48** : 229-235, 2012.
15. Kousari YM, Pollock AN. Isolated fallopian tube torsion with paraovarian cyst. *Pediatr Emerg Care*, **32**(11) : 817-819, 2016.
16. Raban O, Zilber H, Hadar E, *et al.* Isolated Fallopian tube torsion : a unique ultrasound identity or a serial copycat?. *J Ultrasound Med*, **37** : 2387-2393, 2018.
17. Mazouni C, Bretelle F, Menard JP, Blanc B, Gamberre M. Diagnosis of adnexal torsion and predictive factors of adnexal necrosis. *Gynecol Obstet Fertil*, **33**(3) : 102-106, 2005.
18. Webster KW, Scott SM, Huguelet PS. *J Pediatr Adolesc Gynecol*, **30**(5) : 578-581, 2017.