



Brain hypothermia therapy for neonatal hypoxic-ischemic encephalopathy with a severely elevated serum creatine kinase level

メタデータ	<p>言語: English</p> <p>出版者: The Fukushima Society of Medical Science</p> <p>公開日: 2015-08-05</p> <p>キーワード (Ja):</p> <p>キーワード (En): creatine kinase, hypothermia, hypoxic-ischemic encephalopathy</p> <p>作成者: Kinoshita, Hidetoshi, Imamura, Takashi, Maeda, Hajime, Shibukawa, Yasuko, Fukuda, Yutaka, Kin, Shogo, Ariga, Hiromichi, Nagasawa, Katsutoshi</p> <p>メールアドレス:</p> <p>所属:</p>
URL	<p>https://fmu.repo.nii.ac.jp/records/2001894</p>

[Case Report]

BRAIN HYPOTHERMIA THERAPY FOR NEONATAL HYPOXIC-ISCHEMIC ENCEPHALOPATHY WITH A SEVERELY ELEVATED SERUM CREATINE KINASE LEVEL

HIDETOSHI KINOSHITA¹⁾, TAKASHI IMAMURA¹⁾, HAJIME MAEDA¹⁾,
YASUKO SHIBUKAWA¹⁾, YUTAKA FUKUDA¹⁾, SHOGO KIN²⁾,
HIROMICHI ARIGA³⁾ and KATSUTOSHI NAGASAWA¹⁾

Departments of ¹⁾Pediatrics, ²⁾Obstetrics and Gynecology, Takeda General Hospital, Aizu Wakamatsu, Fukushima, Japan, ³⁾Department of Pediatrics, Ohta General Hospital, Koriyama, Fukushima, Japan

(Received October 31, 2014, accepted March 17, 2015)

Abstract : Several studies have shown that brain hypothermia therapy (BHT) after neonatal hypoxic-ischemic encephalopathy (HIE) can improve neurodevelopmental outcomes. However, there have been no reports of the neurodevelopmental outcomes for the infant with a serum creatine kinase (CK) level above 20,000 IU/L in association with neonatal HIE. We report a female infant with a very high serum CK level (26,428 IU/L) associated with neonatal asphyxia. We diagnosed this infant with moderate HIE, and BHT was achieved by head cooling within 6 hours after birth to an esophageal temperature of 34.5°C. There were no significant adverse events during BHT, and the CK level spontaneously decreased. Although we report only the short-term outcomes for this case, she presents neurodevelopmental delays at the age of 18 months. It may be correlated between high serum CK level and long-term neurodevelopmental delays.

Abbreviations : CK, creatine kinase ; HIE, hypoxic-ischemic encephalopathy ; BHT, brain hypothermia therapy ; NRFS, non-reassuring fetal status ; CK-MB, creatine kinase-myocardial band ; MRI, magnetic resonance imaging ; CK-BB, creatine kinase-brain band.

Key words : creatine kinase, hypothermia, hypoxic-ischemic encephalopathy

INTRODUCTION

There have been no reports on the clinical course and neurodevelopmental outcomes of patients with neonatal asphyxia and associated very high serum creatine kinase (CK) levels of above 20,000 IU/L. We experienced a rare case of a female infant with a severely elevated serum CK level (26,428 IU/L) associated with neonatal asphyxia at birth. The infant, suffering from moderate hypoxic-ischemic encephalopathy (HIE), was successfully treated with brain hypothermia therapy (BHT). This is the first report to present that the clinical course and short-term outcome for a patient with neonatal HIE and an associated very high serum CK level.

CASE REPORT

A 29-year-old Japanese woman was admitted to Takeda General Hospital complaining of diminished fetal movement at 39 weeks of gestation. She was a healthy woman (gravida 0, para 0) with no medical history, no family histories of neurodevelopmental disorder and no abnormal findings during pregnancy. Fetal heart rate monitoring had already shown late deceleration and no acceleration, and a baseline of 150 to 160 bpm with minimal variability. Doppler ultrasonography revealed oligohydramnios, ascites and an absence of fetal breathing movements. The umbilical artery pulsatility index was 0.62, and middle cerebral artery flow was undetectable. The patient was diagnosed with non-reassuring fetal status

(NRFS) patterns, and an emergency cesarean section was performed. She delivered a 3,032 g surviving female infant without any definite anomalies. Umbilical artery blood gas analysis revealed a pH of 7.101, pO_2 of 11.6 mmHg, pCO_2 of 75.6 mmHg, with a base excess of -8.7 mmol/L. Her Apgar scores were 2 and 6 at 1 and 5 minutes after birth, respectively. She was intubated with an endotracheal tube soon after birth due to severe respiratory disorders, and admitted to the neonatal intensive care unit in our hospital. On admission, she was immediately started on mechanical ventilation, and laboratory tests were performed. The levels of deviation enzymes were significantly elevated (CK ; 26,428 IU/L, CK myocardial band (MB) ; 1,690 IU/L, aspartate aminotransferase ; 923 IU/L, alanine aminotransferase ; 202 IU/L, lactate dehydrogenase ; 4,307 IU/L, and alkaline phosphatase ; 1,171 IU/L). Although, ultrasonography of the head revealed no abnormal findings, the patient experienced a number of seizures immediately after birth. She also showed lethargic consciousness, moderate hypotonia and absent Moro reflex. We diagnosed her as having moderate HIE based on Sarnat staging¹⁾. This case satisfied the criteria of the Japanese BHT guideline²⁾. BHT was performed for this infant using head cooling (ArcticSun 2000, Medivance, USA) within 6 hours after birth to an esophageal temperature of 34.5°C. The esophageal probe was placed in the lower third of esophagus, and this temperature was evaluated as a brain temperature³⁾. The esophageal temperature was maintained at 34.5°C for 72 hours, and rewarming was allowed to

increase by 0.5°C per day to 35.5°C over 48 hours. The BHT could be completed without significant adverse events. At five days after birth, the infant could be removed from respiratory management. The severely high serum CK level spontaneously decreased, from 26,428 IU/L at birth, to 18,832 IU/L at one day after birth, 7,388 IU/L at two days after birth, 2,113 IU/L at three days after birth, 806 IU/L at four days after birth, and to 335 IU/L at five days after birth (Fig. 1), and her general condition was improved. She was discharged from our hospital at 25 days after birth. Her electroencephalogram results and automated auditory brain-stem response were normal at one month after birth. The first session of brain magnetic resonance imaging (MRI) was also performed, revealing the frontal cortex atrophy and low signals in a portion of the left lentiform nucleus (Fig. 2-A), left periventricular white matter and left cerebellum, those low signals were suggested as possible of hemorrhage. She has been regularly followed up, and without signs of epilepsy by a pediatrician. The second session of brain MRI at 10 months after birth revealed mild diffuse atrophy (Fig. 2-B). Her developmental score as evaluated using the Enjoji Scale of Infant Analytical Developmental Test (Enjoji and Aiya, 1980, printed by Keiotusin, Tokyo, Japan) was 84.7 and 64.0 at the age of 12 and 18 months, respectively.

DISCUSSION

BHT was successfully achieved in this infant

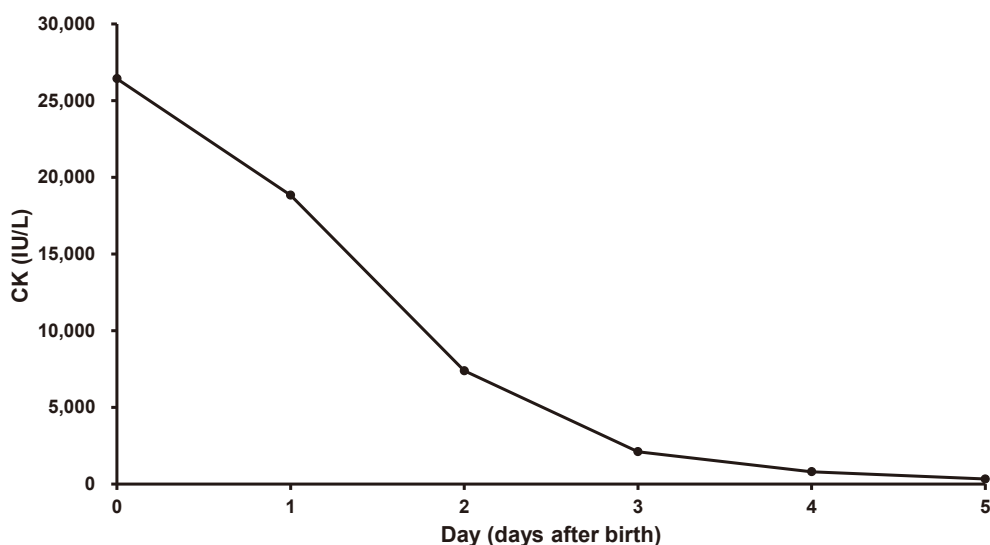

Fig. 1. The serum CK level was the highest (26,428 IU/L) at birth, and then decreased spontaneously during the brain hypothermia therapy without leading to multiple organ failure. That level was 335 IU/L at five days after birth.

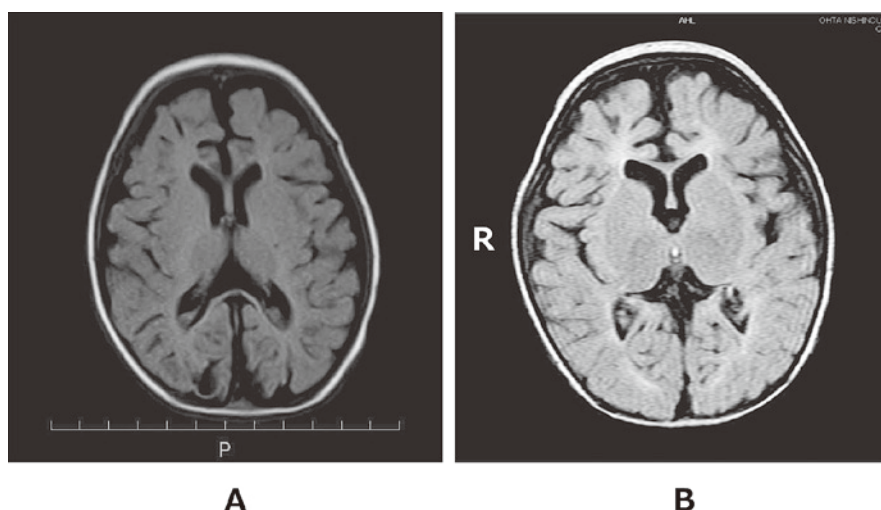

Fig. 2-A. The first session of MRI at one month of age (Fluid-attenuated inversion recovery imaging sequences in the transverse plane) showed the frontal cortex atrophy and a low signal in a portion of the left lentiform nucleus. 2-B. The second session of imaging at ten months of age (Fluid-attenuated inversion recovery imaging sequences in the transverse plane) showed mild diffuse atrophy.

suffering from moderate HIE with an associated very high serum CK level (26,428 IU/L) at birth by head cooling within 6 hours after birth to an esophageal temperature of 34.5°C. Neonatal asphyxia is a condition in which the brain is subjected to hypoxia, ischemia and hypercarbia, and can be caused by acute interruption of umbilical blood flow, premature placental separation, chronic uteroplacental insufficiency and failure to execute a proper resuscitation⁴. In this case, the delivered placenta and umbilical cord had no abnormal findings. Fetal ultrasonography revealed no abnormal findings until a few days prior to intervention. However, the final findings revealed oligohydramnios, fetal ascites and no rupture of membranes. Although the reason for NRFS in the present case is not clear, we speculate that the oligohydramnios and fetal ascites might be associated with NRFS, and which consequently might be resulted in the elevation observed in deviation enzyme levels at birth.

Although infants with mild HIE show no subsequent deficits, neurological sequelae (or death) have been reported to be 24% (5%) and 20% (80%) in moderate and severe HIE infants, respectively⁵. CK is an isoenzyme that is widely recognized in identifying damaged tissue, and is composed of varying combinations of subunits; including a dimer in the skeletal muscle and brain⁶. It has been reported that muscular dystrophies and rhabdomyolysis result in very high serum CK levels. The usual serum CK level is 15,000–35,000 IU/L in Duchene type of muscular dystrophy⁷. On the other hand, in healthy infants, the serum CK level is 70–380 IU/L

at birth⁸. The CK-MB-/CK ratios are 0.3–3.1% and 1.4–5.4% at birth and at 72–100 hours after birth, respectively⁹, whereas the ratio was 6.3% at birth in our case. Further, in healthy infants, the CK brain band (BB)-/CK ratios are 0.3–10.5% and 5.1–13.3% at birth and at 72–100 hours after birth, respectively⁹. Although we did not check the CK isoenzymes at birth in our case, applying the CK-BB level to the above ratio, the level can be estimated to be 1,000–3,500 IU/L. Nagdyman reported elevated serum CK-BB concentrations in infants with moderate or severe HIE within 24 hours after birth, with an average serum CK-BB level 46.5 IU/L (range, 21.4–83.0 IU/L), but it was not correlated with long-term neurodevelopmental delays^{10,11}. As those studies included few cases with high serum CK levels such as that reported herein, the serum CK-BB level was of limited value in predicting severe brain damage after birth asphyxia. There are various biochemical indicators related to the severity of fetal distress or neonatal asphyxia; however, there are few reports focusing on the association between serum CK level and developmental outcome. In our short-term case, the developmental score at the age of 18 months is lower than the age of 12 months, and the brain MRI revealed mild atrophy at the age of 10 months. It may be possible to correlate high serum CK levels and long-term neurodevelopmental delays. Carefully observation and regular follow up is, therefore, considered to be necessary.

To the best of our knowledge, there have been no reports of CK levels as high as 26,428 IU/L in as-

sociation with neonatal HIE and for which BHT was performed. Based on the China study group, which showed that mild hypothermia decreased the incidence of death or severe disability among infants with moderate or severe HIE, and there was no significant increase in adverse events¹²⁾, BHT was successfully applied in our case by head cooling to an the esophageal temperature of 34.5°C. Consensus on Science with Treatment Recommendations showed that the temperature during rewarming should be increased by 0.5°C per hour over at least 4 hours²⁾. On the other hand, it was reported and recommended that rewarming for comatose adult survivors of cardiac arrest should be performed slowly and the body temperature kept within the normal range for up to 48 hours¹³⁾. Hayashi suggested that the rewarming time should be adjusted according to the severity of brain injury as short-term hypothermia in case of severe brain damage may worsen the outcome and brain injury mechanisms may progress with rewarming¹⁴⁾. As we were concerned that our patient might suffer multiple organ failure, we set the rewarming period at 48 hours. Although multiple organ failure can occur in association with severe asphyxia, there were safety and no significant adverse events during the BHT, and the CK level spontaneously decreased in this case.

Although we report only the short-term outcomes for this case, she presents neurodevelopmental delays at the age of 18 months. It may be correlated between high serum CK level and long-term neurodevelopmental delays. Clinical expectations regarding the development of effective management and treatment strategies for HIE infants with severely elevated serum CK levels during the neonatal period can only be formulated as more cases are encountered.

DECLARATION OF INTEREST

the authors report no conflicts of interest. The authors alone are responsible for the content and writing of the article.

REFERENCES

1. Sarnat HB, Sarnat MS. Neonatal encephalopathy following fetal distress. A clinical and electroencephalographic study. *Arch Neurol*, **33** : 696-705, 1976.
2. The International Liaison Committee on Resuscitation. Consensus on Science With Treatment Recommendation 2010 : Japan Resuscitation Council Guidelines ; 2010.
3. Shankaran S, Laptook A, Wright LL, et al. Whole-body hypothermia for neonatal encephalopathy : animal observations as a basis for a randomized, controlled pilot study in term infants. *Pediatrics*, **110** : 377-385, 2002.
4. Rozance PJ, Rosenberg AA. The Neonate. In : Gabbe SG, Niebyl JR, Simpson JL, Landon MB, Galan HL, Jauniaux ER.M, *et al.*, eds. *Obstetrics*. 6th ed. Saunders, Philadelphia, 481-516, 2012.
5. Volpe JJ. Hypoxic-ischemic encephalopathy. In : Volpe JJ, editor. *Neurology of the Newborn*. 5th ed. Saunders, Philadelphia, 400-480, 2008.
6. Pincus MR, Abraham NZ, Cart RP. Clinical enzymology. In : McPherson RA, Pincus MR, eds. *Henry's Clinical Diagnosis and Management by Laboratory Methods*. 22nd ed. Saunders, Philadelphia, 273-295, 2011.
7. Sarnat HB. Muscular Dystrophies. In : Kliegman RM, Stanton BF, St. Geme JW, Schor NF, Behrman RE, eds. *Nelson Textbook of Pediatrics*. 19th ed. Saunders, Philadelphia, 2119-2120, 2011.
8. Ayling RM, Bowron A. Neonatal biochemical reference ranges. In : Rennie JM, editor. *Rennie & Robertson's Textbook of Neonatology*. 5th ed. Churchill livingstone, London, 1309-1317, 2012.
9. Lo SF. Reference Intervals for Laboratory Tests and Procedures. In : Kliegman RM, Stanton BF, St. Geme JW, Schor NF, Behrman RE, eds. *Nelson Textbook of Pediatrics*. 19th ed. Saunders, Philadelphia, 2011.
10. Nagdyman N, Komen W, Ko HK, Mullur C, Obladen M. Early biochemical indicators of hypoxic-ischemic encephalopathy after birth asphyxia. *Pediatr Res*, **49** : 502-506, 2001.
11. Nagdyman N, Grimmer I, Scholz T, Muller C, Obladen M. Predictive value of brain-specific proteins in serum for neurodevelopmental outcome after birth asphyxia. *Pediatr Res*, **54** : 270-275, 2003.
12. Zhou WH, Cheng GQ, Shao XM, *et al.* Selective head cooling with mild systemic hypothermia after neonatal hypoxic-ischemic encephalopathy : a multicenter randomized controlled trial in China. *J Pediatr*, **157** : 367-372, 2010.
13. Holter M. Targeted temperature management for comatose survivors of cardiac arrest. *N Engl J Med*, **363** : 1256-1264, 2010.
14. Hayashi N. Management of pitfalls for the successful clinical use of hypothermia treatment. *J Neurotrauma*, **26** : 445-453, 2009.